TSANGLAO, et al. PIGEON BREEDERS' DISEASE

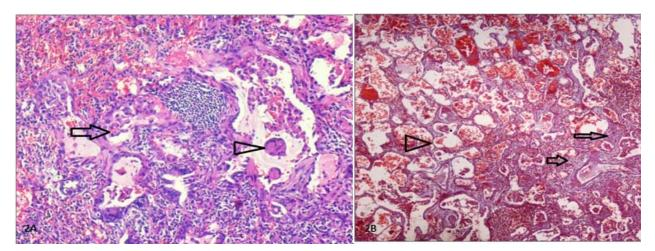

WEB FIG. 1 (a): Alveolar congestion (upper left field), intra alveolar foamy histiocytes (arrow) and multinucleated giant cells (arrow head) along with confluent interstitial chronic inflammatory infiltrate. H&E stain (40x); (b): Masson trichrome stain (20x): Patchy interstitial fibrosis. Red: blood, purple/blue: interstitium. (Arrow head: normal septa between alveoli, Arrows: thickened interstitium between two alveoli s/o interstitial fibrosis).