BISHERWAL, et al.

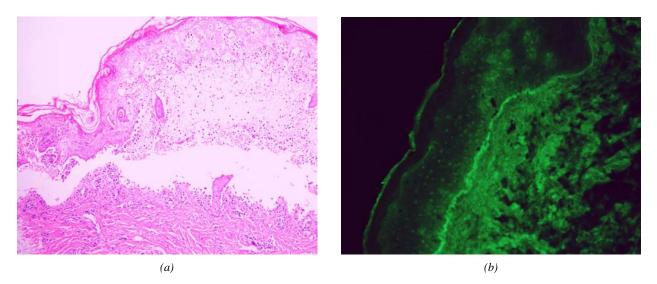

WEB FIG. 1 (*a*) *Histological examination showing subepidermal bulla with exudation and infiltrate comprising multiple eosinophils* (*Hematoxylin and Eosin X 100*); (*b*) *direct immunofluorescence shows linear deposits of Ig G at dermo-epidermal junction.*